# Review of Periventricular Structures of the CNS

START



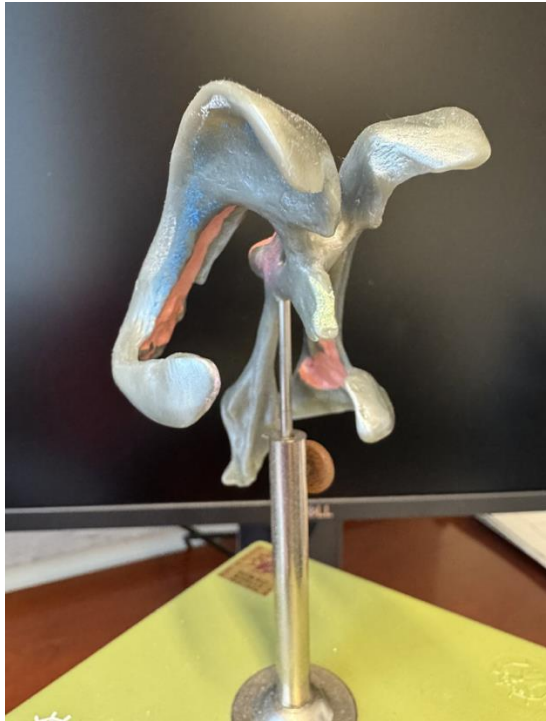

FINISH



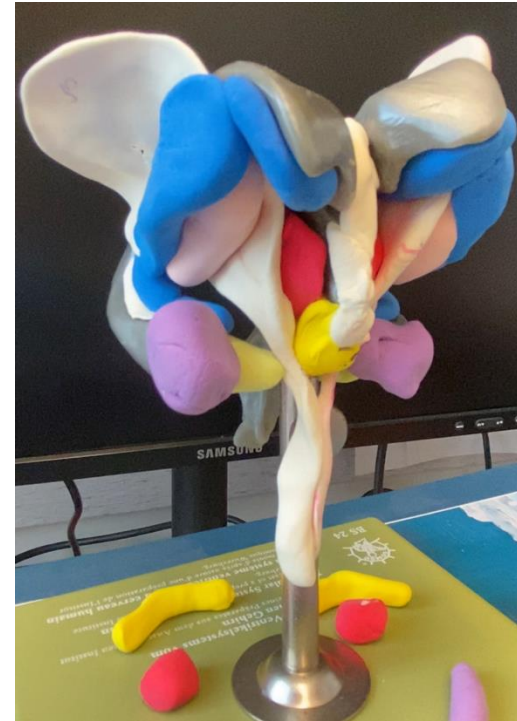

## FIBER TRACTS

Fornix: white

Internal capsule: white

## BASAL NUCLEI (Basal ganglia)

Caudate: blue

Putamen: blue

Globus pallidus: pink

## OTHER STRUCTURES

Thalamus: red

Hippocampus: yellow

Hypothalamus: yellow

Amygdaloid body (amygdala): purple